Combined myectomy with posterior left ventricular outflow tract enlargement for diffuse subvalvular aortic stenosis: a disease-modifying reconstruction?

Kaung Sithu Sett^{1*,**}, Maciej Rachwalik^{2**}, Marta Obremska³, Izabella Uchmanowicz⁴, Roman Przybylski²

¹Faculty of Medicine, Wroclaw Medical University, Wroclaw, Poland ²Department of Cardiac Surgery and Heart Transplantation, Institute of Heart Diseases, Faculty of Medicine, Wroclaw Medical University, Wroclaw, Poland ³Department of Cardiovascular Imaging, Institute of Heart Diseases, Faculty of Medicine, Wroclaw Medical University, Wroclaw, Poland

⁴Department of Internal Medicine Nursing, Faculty of Health Sciences, Wroclaw Medical University, Wroclaw, Poland

**Sett and Rachwalik contributed equally to this work.

Submitted: 25 July 2024; Accepted: 16 August 2024 Online publication: 27 August 2024

Arch Med Sci 2024; 20 (5): 1736–1739 DOI: https://doi.org/10.5114/aoms/192403 Copyright © 2024 Termedia & Banach

Subvalvular aortic stenosis (SAS) is a rare disease of pathological fibromuscular proliferation within the left ventricular outflow tract (LVOT) [1, 2], forming discrete or diffuse stenotic lesions and leading to a gradual manifestation of LVOT obstruction (LVOTO) [1–3]. Diffuse (tunnel-type) stenosis, in particular, has a progressive and highly recurrent natural history, and presents a more technically challenging surgery [1]. Aggressive resection is required for adequate relief of obstruction [2–5], and residual disease may lead to recurrent stenosis [5, 6].

The Commando procedure involves simultaneous aortic valve replacement (AVR), mitral valve replacement (MVR), and reconstruction of the aortomitral curtain (AMC), which may be performed concomitantly to myectomy. Outcomes of the Commando procedure have previously been reported for at least 1 case of SAS [7]. This article concerning the use of the Commando procedure in combination with myectomy for a severe recurrent case of diffuse SAS: (1) reports early clinical outcomes, (2) discusses the significance of strategic LVOT reconstruction in the modification of the hemodynamic and geometric factors involved in pathogenesis of recurrent SAS, and (3) examines the role of the Commando procedure in diffuse SAS.

A 26-year-old female presented with NYHA II–III symptoms from recurrent SAS with complications of severe aortic regurgitation (AR), moderate mitral stenosis (MS) and mild mitral regurgitation (MR). This disease was associated with a history of congenital atrioventricular septal defect (AVSD), which was surgically closed at the age of 18 months; in the following 10 years she developed her index SAS and AR for which she underwent surgical resection and aortic valve repair at the age of 12 years.

Multimodal imaging (Figure 1) revealed a diffuse tunnel-type stenosis (mean LVOT diameter = 1.6 cm) along with a discrete membranous lesion, resulting in LVOTO with gradients of 136/91 mm Hg (peak/mean) and maximum flow velocity (Vmax) of 5.8 m/s. Fibromuscular lesions

*Corresponding author:

Kaung Sithu Sett Department of Cardiac Surgery and Heart Transplantation Institute of Heart Diseases 213 Borowska St 50-556 Wrocław, Poland Phone: +48 71 736 41 00 E-mail: k6.sett@gmail.com



Attribution-NonCommercial-ShareAlike 4.0 International (CC BY -NC -SA 4.0). License (http://creativecommons.org/licenses/by-nc-sa/4.0/).

Creative Commons licenses: This is an Open Access article distributed under the terms of the Creative Commons Attribution-NonCommercial-ShareAlike 4.0 International (CC BY, NC -SA 4.0) License (http://creative.commons.org/license

Combined myectomy with posterior left ventricular outflow tract enlargement for diffuse subvalvular aortic stenosis: a disease-modifying reconstruction?

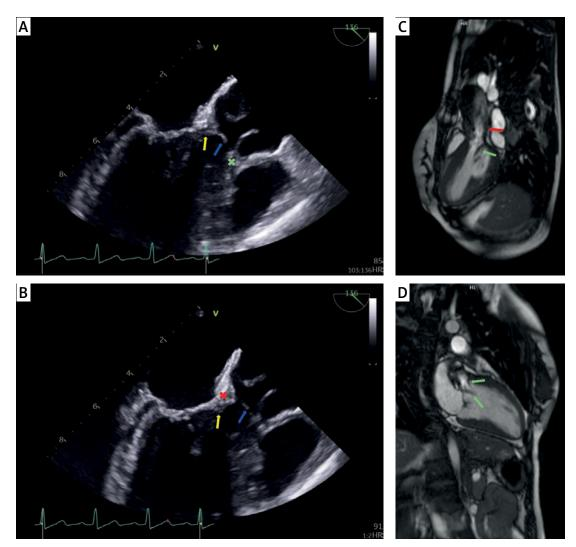

Figure 1. A, B – Transesophageal echocardiography, long-axis view: membranous and tunnel-like structures (blue and yellow arrows, respectively) with involvement of the base of the right coronary cusp (green cross) and the intervalvular fibrosa (red cross), C, D – Cardiac magnetic resonance: subaortic membrane (green arrows) with features of accelerated blood flow (red arrow)

extended across the heavily thickened AMC and anterior mitral leaflet (AML), and merged into the base of the aortic valve (AV) cusps, leading to limited mobility and coaptation defects. AR fraction was 50% with holodiastolic flow reversal, MR fraction 30%, mitral gradient of 14.7/7.7 mm Hg, and mitral valve (MV) area of 1.6 cm². The interventricular septum (IVS) was mildly hypertrophic with postoperative morphologic changes and a thickness (IVSd) of 1.3 cm.

The stenosis was severe [1], and necessitated very aggressive resection for adequate relief to an acceptable postoperative gradient. Due to the heavily thickened AMC forming the bulk of the obstruction, this warranted full-thickness resection of the AMC in addition to the planned septal myectomy and AVR. Due to the patient's wishes for a sustained durable period of freedom from reintervention in her early/middle age, and the limited possibilities of future reinterventions, definitive management of MV disease was also a priority. For this reason, elective MVR was proposed at the time of concomitant surgery. The (patient-specific) risk of SAS recurrence is high. Through reconstruction of the fibrous skeleton (the Commando procedure), annular enlargement and "posterior LVOT-plasty" could be performed to maximally unload pressure gradients, correct turbulent flow, and mitigate shear stress injury. Ultimately, by surgical modification of the hemodynamic and geometric factors involved in the pathogenesis of fibromuscular proliferation (and with wider diameters better tolerating recurrent stenosis), this strategy could potentially delay or avoid the need for reoperation.

A cautious but otherwise standard sternotomy was performed and, due to past surgical history, cardiopulmonary bypass was established with peripheral cannulation. The AV and MV were ex-

posed simultaneously through a continuous incision opening into the aorta and left atrium. Both native valves were excised. Intraoperative findings reported more severe pathologic changes that extended beyond the AMC and necessitated a wider resection of the intervalvular fibrous skeleton than was anticipated. Through the common left ventricular orifice (Figure 2 A), myectomy of the IVS was performed. 25 mm mitral and 21 mm aortic On-X (mechanical) valves were implanted into their remaining hemiannuli (Figure 2 B), and the fibrous skeleton was reconstructed around the prosthetic valves using a tailored patch of bovine pericardium. Upon this structure, a second patch of pericardium was used to reconstruct the left atrium and the aortic root. Cardiopulmonary bypass time was 294 min and cross-clamp time was 140 min. The patient was weaned off cardiopulmonary bypass without incident.

Two units of blood products were transfused postoperatively. No other operative morbidities were reported. There were no conduction disturbances. The patient was extubated within 12 h and discharged from intensive care within 24 h. The combined LVOT-AV gradient was 19/12 mm Hg. AV area was 2.4 cm² (1.39 cm²/m²). The patient was in NYHA I–II function class at discharge on postoperative day 8. Trivial pleural effusion was noted on 2-week follow-up; the first four weekly follow-ups were otherwise unremarkable.

Progressive SAS results in increasingly detrimental consequences of AV injury and ventricular hypertrophy [1, 6], and higher preoperative and/ or postoperative gradients have been associated with worse outcomes (recurrence/reoperation) [1– 3, 6, 8–10]. Based on these findings, authors have suggested that early intervention [6] and/or complete relief of obstruction [1-3, 5, 6, 11, 12] may improve outcomes. The Konno procedures (Konno-Rastan or modified Konno) provide effective relief of LVOTO with generally favorable outcomes [3, 5, 6, 11–14], and are often considered (in various contexts) to be the definitive surgical option [1–3, 5, 11, 12] if not the treatment of choice [5]. In combination with full-thickness myectomy, the anterior septoplasty allows for maximal enlargement of the LVOT [2, 3], which is believed to lower risk of recurrence or reoperation [2, 3, 6, 11, 12]. However, current understanding of the causal relationship between LVOT enlargement and recurrence risk is incomplete [2, 3]. Some have suggested that, in addition to longer-lasting relief of LVOTO, surgical remodeling of the LVOT may have an additional disease-modifying role by inhibiting recurrent pathological changes [2, 3].

Several limitations must be noted. Both Konno procedures and the Commando procedure are very infrequently performed surgeries. Short- and long-term outcomes of the Commando procedure for SAS are still relatively unknown. Evidence supporting the use of the Konno procedures is, in large part, limited to either single-arm studies [3, 5, 6, 11, 12–15] or from comparison between imper-fectly matched groups. While its (evidence-based)

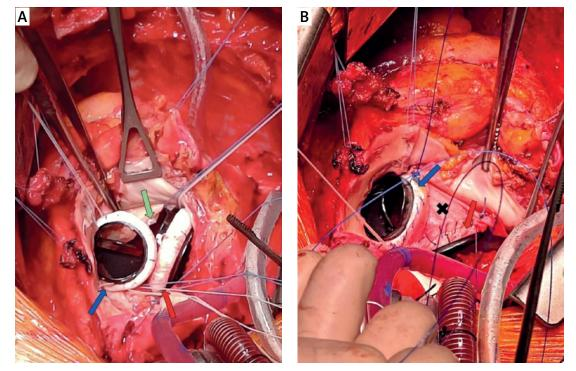

Figure 2. A – Intraoperative view showing the common ventricular orifice (green arrow) with the aortic and mitral prosthetic valves (blue and red arrows, respectively), B – reconstructed fibrous skeleton (black cross)

role of effective LVOTO relief is well-described, the (largely concept-based) disease-modifying role is rarely discussed or considered in the literature. Lastly, a recent study reported that despite early alleviation, recurrence occurs over time after the Konno procedures [15].

In conclusion, the Commando procedure was performed for concomitant and definitive management of AV, MV and AMC disease. The heavily thickened AMC was treated with full-thickness resection, followed by patch reconstruction of the iatrogenic defect. This surgery demonstrated the use of the Commando (posterior LVOT-plasty) procedure in a similar role to the Konno (anterior LVOT-plasty) procedure. Early hemodynamic outcomes were relatively favorable (relative to the high preoperative gradients) and grossly comparable to that of other studies for both the Commando [7] and Konno [3, 5, 6, 10-15] procedures (although these results must be compared and interpreted with caution). Although current findings are supportive of this novel role of the Commando procedure, our collective experience is still very limited in the literature. Also limited is the study of the proposed disease-modifying role, as has been described for the modified Konno procedure [2]. Various studies have identified the hemodynamic and geometric factors associated with recurrence of SAS [2, 3]. Rationally, surgical modification of these pathophysiological factors is promising of considerable benefit. Long-term large-volume studies will be needed to evaluate this; even then, causality is difficult to prove [3].

Acknowledgments

The authors wish to thank Justyna M Sokolska, MD, Institute of Heart Diseases, Wroclaw Medical University for her contributions to the Figures.

Funding

No external funding.

Ethical approval

This publication is ineligible for review by the Ethics Committee of the Wroclaw Medical University and has therefore received exemption. Informed consent was received in writing from the patient.

Conflict of interest

The authors declare no conflict of interest.

1. Aboulhosn J, Child JS. Left ventricular outflow obstruction: subaortic stenosis, bicuspid aortic valve, supravalvar aortic stenosis, and coarctation of the aorta. Circulation 2006; 114: 2412-22.

- 2. Caldarone CA. Left ventricular outflow tract obstruction: the role of the modified Konno procedure. Semin Thorac Cardiovasc Surg Pediatr Card Surg Annu 2003; 6: 98-107.
- 3. Caldarone CA, Van Natta TL, Frazer JR, Behrendt DM. The modified Konno procedure for complex left ventricular outflow tract obstruction. Ann Thorac Surg 2003; 75:147-51.
- 4. Takahashi Y, Hanzawa Y. Modified Konno procedure: surgical management of tunnel-like left ventricular outflow tract stenosis. Gen Thorac Cardiovasc Surg 2014; 62: 3-8.
- 5. Roughneen PT, DeLeon SY, Cetta F, et al. Modified Konno-Rastan procedure for subaortic stenosis: indications, operative techniques, and results. Ann Thorac Surg 1998; 65: 1368-76.
- 6. Brauner R, Laks H, Drinkwater DC Jr, Shvarts O, Eghbali K, Galindo A. Benefits of early surgical repair in fixed subaortic stenosis. J Am Coll Cardiol 1997; 30: 1835-42.
- 7. Kinami H, Kalfa DM, Goldstone AB, et al. The Commando procedure for pediatric patients: a case series. JTCVS Tech 2023; 19: 104-8.
- 8. Ramoğlu MG, Karagözlü S, Uçar T, et al. Long-term follow-up of subvalvular aortic stenosis in children: a single-centre experience. Cardiol Young 2022; 32: 980-7.
- 9. Geva A, McMahon CJ, Gauvreau K, Mohammed L, del Nido PJ, Geva T. Risk factors for reoperation after repair of discrete subaortic stenosis in children. J Am Coll Cardiol 2007; 50: 1498-504.
- 10. Serraf A, Zoghby J, Lacour-Gayet F, et al. Surgical treatment of subaortic stenosis: a seventeen-year experience. J Thorac Cardiovasc Surg 1999; 117: 669-78.
- 11. Matsushima S, Burri M, Strbad M, et al. The Konno operation is a durable option for relief of aortic stenosis in patients with complex left ventricular outflow tract obstruction-a single-center 20-year experience. World J Pediatr Congenit Heart Surg 2019; 10: 678-85.
- 12. van Son JA, Schaff HV, Danielson GK, Hagler DJ, Puga FJ. Surgical treatment of discrete and tunnel subaortic stenosis. Late survival and risk of reoperation. Circulation 1993; 88: II159-69.
- 13. Haider M, Carlson L, Liu H, et al. Management of complex left ventricular outflow tract obstruction: a comparison of konno and modified Konno techniques. Pediatr Cardiol 2021; 42: 614-27.
- 14. Erez E, Tam VK, Williams WH, Kanter KR. The Konno aortoventriculoplasty for repeat aortic valve replacement. Eur J Cardiothorac Surg 2001; 19: 793-6.
- 15. Griffeth EM, Dearani JA, Hassler KR, et al. Late outcomes of Konno-Rastan and modified Konno for left ventricular outflow tract obstruction. Ann Thorac Surg 2024; 117: 973-81.

References