Orthopedics and Traumatology

Delayed multiple arterial haemorrhage after pelvic fracture: report of a rare case

Jiao Dai¹, Junhong He², Shan Gao³, Feng Cao⁴, Ying Ying⁵

¹Department of Traumatic Orthopaedics, Ningbo No. 6 Hospital, Ningbo, China

Submitted: 18 February 2024; Accepted: 1 May 2024 Online publication: 6 June 2024

Arch Med Sci 2024; 20 (4): 1374–1377 DOI: https://doi/org/10.5114/aoms/188204 Copyright © 2024 Termedia & Banach

The pelvis is composed of multiple bones that connect the spine to the bones of the lower limbs [1]. Pelvic fractures are often caused by high-energy trauma, such as car accidents and falls from heights. There are abundant blood vessels near the pelvis, and acute haemorrhage is one of the most common and serious complications of high-energy pelvic fractures [2]. Haemodynamic instability is a clinical feature of haemorrhagic pelvic fractures and can increase the risk of death to 30–60% [3, 4].

It is still unclear what the best treatment choice for early-stage haemorrhagic pelvic fracture care is. Immediate external fixation is an effective method for controlling venous bleeding. For arterial haemorrhage, vascular angiography and embolisation are the main methods used; early identification and embolisation of arterial haemorrhage can improve mortality [5]. However, delayed arterial bleeding, which is more difficult to detect and also more dangerous, is less commonly reported. We report the first case of multiple arterial haemorrhage 3 days after admission in a haemodynamically stable patient with a pelvic fracture and analyse the causes and clinical course. We hope this report provides valuable clinical information on the prevention and identification of delayed arterial haemorrhage in pelvic fracture patients.

A 55-year-old female patient was admitted to our hospital on 9 August 2023, with fractures of the superior and inferior ramus of the left pubis. The patient had both diabetes and hyperlipidaemia, which were treated with medication. Examination after admission showed a blood pressure of 124/79 mm Hg, heart rate of 94 bpm and body temperature of 37.2 . Her numerical rating scale (NRS) pain score was 3, Morse Fall Scale score was 35, and her Caprini score was 7. Computed tomography (CT) revealed multiple fractures of the left ilium and the superior and inferior ramus of the pubis (Figure 1 A): multiple slightly high-density nodules on the medial side of the left pelvic wall were considered a haematoma. Laboratory test results showed a red blood cell count of 3.59×10^{12} /l, haemoglobin at 106 g/l, triglycerides at 2.26 mmol/l, lipoprotein at 0.73 g/l, apolipoprotein E at 27.9 mg/l, and glucose at 17.4 mmol/l.

At 9:00 on 11 August, the patient complained of unbearable abdominal distension and pain. Her blood pressure was 116/65 mm Hg and heart rate, 105 bpm. Since the patient had not defecated for 3 days after admission, constipation was considered the cause. The nurse followed

Corresponding author:

Ying Ying Department of Nursing Ningbo No. 6 Hospital 1059 Zhongshan East Road Ningbo, China

Phone: 158-8844-7607 E-mail: yingyingnbly@163.com



²Department of Pharmacy, Ningbo No. 6 Hospital, Ningbo, China

³Department of Radiology, Ningbo No. 6 Hospital, Ningbo, China

⁴Department of Emergency, Ningbo No. 6 Hospital, Ningbo, China

⁵Department of Nursing, Ningbo No. 6 Hospital, Ningbo, China

the doctor's advice and administered a 20-mL glycerol enema. The patient's abdominal pain was relieved after defecation. However, at 15:00, the nurse found that the patient still had abdominal pain, with a swollen abdomen and obvious tenderness in the lower abdomen. The patient's blood pressure was 117/76 mm Hg, and heart rate was 128 bpm. Arterial haemorrhage was suspected, and laboratory examination showed a red blood cell count of 2.32 × 10¹²/l and haemoglobin at 69 g/l. CT showed fluid and blood accumulation in the abdominal and pelvic cavities and the retroperitoneum; mixed-density shadows were seen in the right lower abdominal cavity (Figure 1 B). An hour later, an enhanced CT scan suggested active bleeding. At 17:45, left internal iliac artery angiography and embolisation were performed. Arteriography showed damage to the left obturator artery, left superficial epigastric artery, and left superficial perineal artery. At 19:30, the patient's blood pressure had decreased to 89/55 mm Hg, and her heart rate was 138 bpm. Three bleeding sites were treated with spring plug embolisation (Figures 2 B-D). Treatment ended at 20:15, and the patient was infused with three units of O-type red blood cells at 20:32; the patient's blood pressure was 108/65 mm Hg, and her heart rate was 130 bpm. At 00:09 on 12 August, the patient was infused with 310 ml of O-type Rh-positive frozen plasma, and her heart rate dropped to 112 bpm with a blood pressure of 122/71 mm Hg. On 13 August, she had a red blood cell count of 3.05×10^{12} /l and haemoglobin at 91 g/l (Figure 3).

On 17 August, the patient had pelvic fracture fixation surgery and was discharged on 24 August

with a blood pressure of 100/58 mm Hg and heart rate of 89 bpm.

The commonly damaged arteries in pelvic fractures include the iliac lumbar, superior gluteal, inferior gluteal, obturator, and internal pudendal arteries [6]. Pelvic fractures caused by blunt trauma are prone to damaging the superior gluteal artery [7], and the location of the sciatic notch is a risk factor for superior gluteal artery injury [8]. Fractures of the lateral part of the sacrum can damage the posterior branch of the internal iliac artery, including the iliac lumbar and superior gluteal arteries.

In this case, the fracture of the superior and inferior branches of the pubis meant a risk of damage to the obturator and the internal pudendal arteries [9]. Delayed bleeding from pelvic fractures is rare; the reason for delayed onset is believed to be the slow formation and rupture of a traumatic pseudoaneurysm caused by vascular injury during the initial trauma period. However, the CT at admission in this case did not indicate a potential risk of bleeding in these three blood vessels. The patient's haemodynamics remained stable until the onset of abdominal pain 72 h later. Damage to the superficial abdominal artery in pelvic fractures has not been reported previously. The superficial abdominal artery originates from the femoral artery and is distributed in the superficial fascia and skin below the anterior abdominal wall. Compared to other arterial vessels mentioned above, it is relatively far from the pelvis.

Abdominal pain is the main symptom of various diseases, including intestinal diseases and arterial bleeding [10]. In this case, when the patient was constipated and her blood pressure and heart

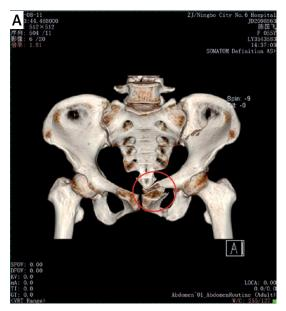

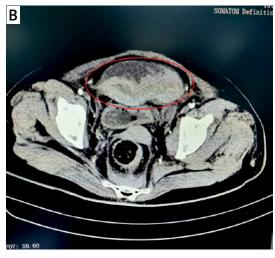

Figure 1. A - 3D reconstruction showed left pubic upper and lower limb fractures. B - CT showed fluid and blood accumulation in the abdominal and pelvic cavities and in the retroperitoneum

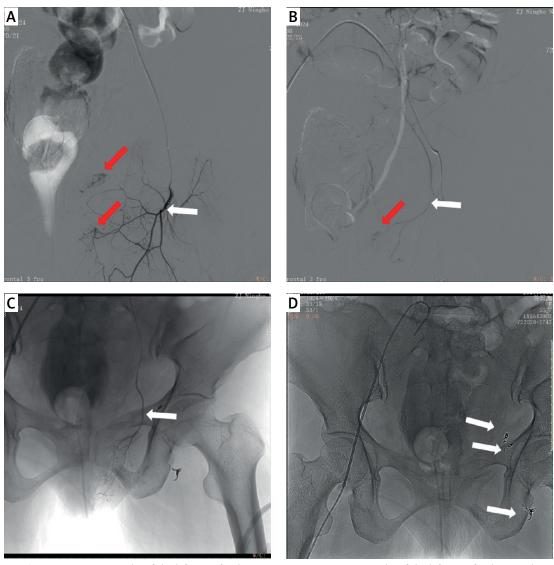

Figure 2. A – Angiography of the left superficial epigastric artery. B – Angiography of the left superficial perineal artery. C – Angiography of the left obturator artery. D – Spring-plug embolisation was performed at the three identified bleeding sites. The red arrows indicate significant bleeding, and the white arrows indicate the embolisation site

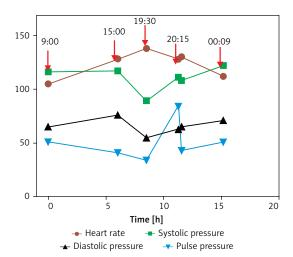

Figure 3. The changes in the patient's heart rate and blood pressure with time began from 9:00

rate did not change significantly, the nurse first considered the abdominal pain to be caused by constipation. The patient's abdominal pain did alleviate after defecation. However, she experienced a significant increase in heart rate after defecation. Because of this, we suspect that the arterial bleeding was caused by defecation; the patient needed to change her position to defecate as she was unable to get out of bed and walk. Although pelvic external fixation can limit and reduce secondary vascular injury in patients [11], it does not completely avoid the potential risks of muscle activity during defecation or changes in posture.

Timely identification of arterial bleeding was crucial for rescuing this patient. Delaying angiography for over 60–90 min or embolisation for more than 3 h can significantly increase mortality [12, 13]. In the present study, the heart rate of

the patient continued to rise with the occurrence of arterial bleeding (Figures 2 A). This suggests that a temporary stabilization of blood pressure is achieved by a compensatory increase in heart rate. This led to a continuous reduction in the pulse pressure difference between systolic and diastolic blood pressure, although the change in blood pressure itself was minimal. After 4 h, the patient's blood pressure significantly decreased, and there was a risk of shock. Focusing on the heart rate and blood pressure changes helps rapidly identify arterial bleeding.

The limitation of this report is that there is no substantial evidence to confirm the cause of delayed bleeding or damage to the superficial abdominal artery. Due to the lack of cases, further analysis of the mechanism of delayed arterial bleeding is not currently possible, though as reports increase, we will continue to conduct further research.

In conclusion, haemodynamically stable patients with pelvic fractures may still have delayed multiple arterial bleeding. The cause of the resulting arterial haemorrhage may be related to changes in patient mobility or posture. When patients have abdominal pain symptoms, nurses should pay attention to haemodynamic changes such as heart rate to identify potential active bleeding. Nursing staff rounds are essential for the timely intervention of arterial bleeding.

Acknowledgments

We thank the patient for participating in this study. We thank all of our colleagues in the hospital who have been involved in the patient's care and study. We would like to thank Editage (www.editage.cn) for English language editing.

Funding

This study was supported by the Medical Health Science and Technology Project of the Zhejiang Provincial Health Commission (2023KY1150).

Ethical approval

The study was approved by the ethics committee of the Ningbo No. 6 Hospital (approval no. 2023-65L).

Conflict of interest

The authors declare no conflict of interest.

References

 Dai J, He J, Ying Y, Huang D, Feng L. Clinical and epidemiological characteristics of 369 patients with pelvic fractures in Eastern Zhejiang Province of China: a retrospective study. BMC Musculoskel Disord 2023; 24: 495.

- 2. Dyer GS, Vrahas MS. Review of the pathophysiology and acute management of haemorrhage in pelvic fracture. Injury 2006; 37: 602-13.
- 3. Costantini TW, Coimbra R, Holcomb JB, et al. Current management of hemorrhage from severe pelvic fractures: results of an American Association for the Surgery of Trauma multi-institutional trial. J Trauma Acute Care Surg 2016; 80: 717-23.
- Miller PR, Moore PS, Mansell E, Meredith JW, Chang MC. External fixation or arteriogram in bleeding pelvic fracture: initial therapy guided by markers of arterial hemorrhage. J Trauma 2003; 54: 437-43.
- Aoki M, Ogura T, Hagiwara S, Nakamura M, Oshima K. Prediction of arterial extravasation in pelvic fracture patients with stable hemodynamics using coagulation biomarkers. World J Emerg Surg 2019; 14: 14.
- Sheridan MK, Blackmore CC, Linnau KF, Hoffer EK, Lomoschitz F, Jurkovich GJ. Can CT predict the source of arterial hemorrhage in patients with pelvic fractures? Emerg Radiol 2002; 9: 188-94.
- Kim Y, Lee W. Hypovolemic shock caused by delayed-onset superior gluteal artery rupture, successfully treated with arteriographic embolization. Acta Chirurg Belg 2018; 118: 380-3.
- 8. Konangamparambath S, Wilkinson JM, Cleveland T, Stockley I. Urinary catheter tamponade to control intra-operative bleeding from the superior gluteal artery: a case report. J Bone Joint Surg Br 2007; 89: 32-3.
- 9. Kachlik D, Vobornik T, Dzupa V, et al. Where and what arteries are most likely injured with pelvic fractures? The influence of localization, shape, and fracture dislocation on the arterial injury during pelvic fractures. Clin Anat 2019; 32: 682-8.
- 10. Sandri A, Regis D, Bizzotto N. Delayed bleeding and pelvic haematoma after low-energy osteoporotic pubic rami fracture in a warfarin patient: an unusual cause of abdominal pain. Case Rep Emerg Med 2014; 2014: 783268.
- 11. Poka A, Libby EP. Indications and techniques for external fixation of the pelvis. Clin Orthop Relat Res 1996; 329: 54-9.
- 12. Tanizaki S, Maeda S, Matano H, Sera M, Nagai H, Ishida H. Time to pelvic embolization for hemodynamically unstable pelvic fractures may affect the survival for delays up to 60 min. Injury 2014; 45: 738-41.
- 13. Balogh Z, Caldwell E, Heetveld M, et al. Institutional practice guidelines on management of pelvic fracture-related hemodynamic instability: do they make a difference? J Trauma 2005; 58: 778-82.